

AD _____

MIPR NO: 90MM0587

TITLE: The Efficacy of Cyanoacrylates in the Primary Closure of
Conjunctival-Scleral Lacerations

PRINCIPAL INVESTIGATOR(S): Brian Cavallaro, MAJ, MC
Rodney Hollifield, MAJ, MC
Thomas Ward, MAJ, MC
Fleming Wertz, COL, MC

CONTRACTING ORGANIZATION: Walter Reed Army Medical Center
Washington, DC 20307-5001

REPORT DATE: February 15, 1995

TYPE OF REPORT: Final



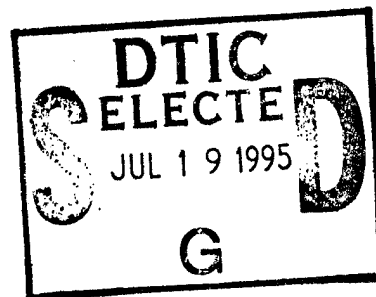

PREPARED FOR: Commander
U.S. Army Medical Research and Materiel Command
Fort Detrick, Maryland 21702-5012

DISTRIBUTION STATEMENT: Approved for public release;
distribution unlimited

The views, opinions and/or findings contained in this report are those of the author(s) and should not be construed as an official Department of the Army position, policy or decision unless so designated by other documentation.

19950718 009

DTIC QUALITY INSPECTED 1

REPORT DOCUMENTATION PAGE			Form Approved OMB No. 0704-0188	
Public reporting burden for this collection of information is estimated to average 1 hour per response, including the time for reviewing instructions, searching existing data sources, gathering and maintaining the data needed, and completing and reviewing the collection of information. Send comments regarding this burden estimate or any other aspect of this collection of information, including suggestions for reducing this burden, to Washington Headquarters Services, Directorate for Information Operations and Reports, 1215 Jefferson Davis Highway, Suite 1204, Arlington, VA 22202-4302, and to the Office of Management and Budget, Paperwork Reduction Project (0704-0188), Washington, DC 20503.				
1. AGENCY USE ONLY (Leave blank)		2. REPORT DATE February 15, 1995	3. REPORT TYPE AND DATES COVERED Final (June 18, 1990 - February 15, 1994)	
4. TITLE AND SUBTITLE The Efficacy of Cyanoacrylates in the Primary Closure of Conjunctival-Scleral Lacerations			5. FUNDING NUMBERS 90MM0587	
6. AUTHOR(S) MAJ Brian Cavallaro, MC; MAJ Rodney Hollifield, MC; MAJ Thomas Ward, MC; COL Fleming Wertz, MC				
7. PERFORMING ORGANIZATION NAME(S) AND ADDRESS(ES) Walter Reed Army Medical Center Washington, DC 20307-5001			8. PERFORMING ORGANIZATION REPORT NUMBER Protocol 2319	
9. SPONSORING / MONITORING AGENCY NAME(S) AND ADDRESS(ES) U.S. Army Medical Research and Materiel Command Fort Detrick, Maryland 21702-5012			10. SPONSORING / MONITORING AGENCY REPORT NUMBER	
11. SUPPLEMENTARY NOTES				
12a. DISTRIBUTION / AVAILABILITY STATEMENT Approved for public release; distribution unlimited			12b. DISTRIBUTION CODE	
13. ABSTRACT (Maximum 200 words) We designed a study to evaluate the efficacy of cyanoacrylate adhesive (CA) in the temporary closure of scleral lacerations. Ocular injuries are expected to comprise up to 10% of total casualties on the modern battlefield and would overwhelm the limited medical facilities near front lines. An expedient method of stabilizing open eyes is needed. A 6 mm laceration was created 3 mm posterior to the limbus in albino rabbits. The animals were randomized into three groups: standard closure with sutures (13), closure with CA (28), or untreated (21). The animals were euthanized at 2 days, 1, 2, 4, and 8 weeks. On histopathologic examination, a fibrous bridge was noted in all animals by 2 weeks. Prior to fibrous bridge formation, intraocular pressures (IOP's) and dark-adapted electroretinogram (ERG) a- and b-wave amplitudes were lower in open eyes compared to those in which wounds were surgically closed using CA or suture. Flare was increased in open eyes. The clinical course of the CA group compared favorably with eyes closed by the standard suture technique. This study supports the efficacy of using cyanoacrylate adhesive as a temporary, expedient method of closing scleral lacerations.				
14. SUBJECT TERMS Cyanoacrylate Adhesive, Scleral Lacerations			15. NUMBER OF PAGES 19	
			16. PRICE CODE	
17. SECURITY CLASSIFICATION OF REPORT Unclassified	18. SECURITY CLASSIFICATION OF THIS PAGE Unclassified	19. SECURITY CLASSIFICATION OF ABSTRACT Unclassified	20. LIMITATION OF ABSTRACT Unlimited	

GENERAL INSTRUCTIONS FOR COMPLETING SF 298

The Report Documentation Page (RDP) is used in announcing and cataloging reports. It is important that this information be consistent with the rest of the report, particularly the cover and title page. Instructions for filling in each block of the form follow. It is important to *stay within the lines* to meet *optical scanning requirements*.

Block 1. Agency Use Only (Leave blank).

Block 2. Report Date. Full publication date including day, month, and year, if available (e.g. 1 Jan 88). Must cite at least the year.

Block 3. Type of Report and Dates Covered. State whether report is interim, final, etc. If applicable, enter inclusive report dates (e.g. 10 Jun 87 - 30 Jun 88).

Block 4. Title and Subtitle. A title is taken from the part of the report that provides the most meaningful and complete information. When a report is prepared in more than one volume, repeat the primary title, add volume number, and include subtitle for the specific volume. On classified documents enter the title classification in parentheses.

Block 5. Funding Numbers. To include contract and grant numbers; may include program element number(s), project number(s), task number(s), and work unit number(s). Use the following labels:

C - Contract	PR - Project
G - Grant	TA - Task
PE - Program Element	WU - Work Unit Accession No.

Block 6. Author(s). Name(s) of person(s) responsible for writing the report, performing the research, or credited with the content of the report. If editor or compiler, this should follow the name(s).

Block 7. Performing Organization Name(s) and Address(es). Self-explanatory.

Block 8. Performing Organization Report Number. Enter the unique alphanumeric report number(s) assigned by the organization performing the report.

Block 9. Sponsoring/Monitoring Agency Name(s) and Address(es). Self-explanatory.

Block 10. Sponsoring/Monitoring Agency Report Number. (If known)

Block 11. Supplementary Notes. Enter information not included elsewhere such as: Prepared in cooperation with...; Trans. of...; To be published in.... When a report is revised, include a statement whether the new report supersedes or supplements the older report.

Block 12a. Distribution/Availability Statement. Denotes public availability or limitations. Cite any availability to the public. Enter additional limitations or special markings in all capitals (e.g. NOFORN, REL, ITAR).

DOD - See DoDD 5230.24, "Distribution Statements on Technical Documents."

DOE - See authorities.

NASA - See Handbook NHB 2200.2.

NTIS - Leave blank.

Block 12b. Distribution Code.

DOD - Leave blank.

DOE - Enter DOE distribution categories from the Standard Distribution for Unclassified Scientific and Technical Reports.

NASA - Leave blank.

NTIS - Leave blank.

Block 13. Abstract. Include a brief (*Maximum 200 words*) factual summary of the most significant information contained in the report.

Block 14. Subject Terms. Keywords or phrases identifying major subjects in the report.

Block 15. Number of Pages. Enter the total number of pages.

Block 16. Price Code. Enter appropriate price code (*NTIS only*).

Blocks 17. - 19. Security Classifications. Self-explanatory. Enter U.S. Security Classification in accordance with U.S. Security Regulations (i.e., UNCLASSIFIED). If form contains classified information, stamp classification on the top and bottom of the page.

Block 20. Limitation of Abstract. This block must be completed to assign a limitation to the abstract. Enter either UL (unlimited) or SAR (same as report). An entry in this block is necessary if the abstract is to be limited. If blank, the abstract is assumed to be unlimited.

DISCLAIMER NOTICE



THIS DOCUMENT IS BEST QUALITY AVAILABLE. THE COPY FURNISHED TO DTIC CONTAINED A SIGNIFICANT NUMBER OF COLOR PAGES WHICH DO NOT REPRODUCE LEGIBLY ON BLACK AND WHITE MICROFICHE.

FOREWORD

Opinions, interpretations, conclusions and recommendations are those of the author and are not necessarily endorsed by the US Army.

Where copyrighted material is quoted, permission has been obtained to use such material.

Where material from documents designated for limited distribution is quoted, permission has been obtained to use the material.

Citations of commercial organizations and trade names in this report do not constitute an official Department of Army endorsement or approval of the products or services of these organizations.

In conducting research using animals, the investigator(s) adhered to the "Guide for the Care and Use of Laboratory Animals," prepared by the Committee on Care and Use of Laboratory Animals of the Institute of Laboratory Resources, National Research Council (NIH Publication No. 86-23, Revised 1985).

For the protection of human subjects, the investigator(s) adhered to policies of applicable Federal Law 45 CFR 46.

In conducting research utilizing recombinant DNA technology, the investigator(s) adhered to current guidelines promulgated by the National Institutes of Health.

In the conduct of research utilizing recombinant DNA, the investigator(s) adhered to the NIH Guidelines for Research Involving Recombinant DNA Molecules.

In the conduct of research involving hazardous organisms, the investigator(s) adhered to the CDC-NIH Guide for Biosafety in Microbiological and Biomedical Laboratories.

Edm Hall Jr 15 Feb 95
PI - Signature Date

TABLE OF CONTENTS

Abstract	1
Background	1
Methods and Materials	2
Results	3
Discussion	4
Conclusions	5
References	5
Figure 1	6
Figure 2	7
Figure 3	8
Figure 4	9
Figure 5	10
Figure 6	11
Figure 7	13
Figure 8	14

Accession For	
NTIS CRA&I	<input checked="" type="checkbox"/>
DTIC TAB	<input type="checkbox"/>
Unannounced	<input type="checkbox"/>
Justification	
By	
Distribution /	
Availability Codes	
Dist	Avail and/or Special
A-1	

ABSTRACT

We designed a study to evaluate the efficacy of cyanoacrylate adhesive (CA) in the temporary closure of scleral lacerations. Ocular injuries are expected to comprise up to 10% of total casualties on the modern battlefield and would overwhelm the limited medical facilities near front lines. An expedient method of stabilizing open eyes is needed. A 6 mm laceration was created 3 mm posterior to the limbus in albino rabbits. The animals were randomized into three groups: standard closure with sutures (13), closure with CA (28), or untreated (21). The animals were evaluated by clinical exam, intraocular pressure (IOP), and bright-flash electroretinogram (ERG) prior to both wound placement and enucleation. The animals were euthanized at 2 days, 1, 2, 4, and 8 weeks. On histopathologic examination, a fibrous bridge was noted in all animals by 2 weeks. Prior to fibrous bridge formation, IOP's and dark-adapted ERG a- and b-wave amplitudes were lower in open eyes compared to those in which wounds were surgically closed using CA or suture. Anterior chamber flare was increased in open eyes. The clinical course of the CA group compared favorably with eyes closed by the standard suture technique. This study supports the efficacy of using cyanoacrylate adhesive as a temporary, expedient method of closing scleral lacerations.

BACKGROUND

Ocular injuries are of increasing significance in war. The incidence of eye injuries sustained by American forces has increased with the deployment of modern munitions, reaching 9% of total casualties in Vietnam (1). In Combat Support Hospitals, ophthalmologists have limited time and resources for the closure of scleral lacerations. Inadequate closure places the soldier at risk for expulsion of eye contents and/or infection during evacuation to fully equipped medical facilities (2). An expedient method of

stabilizing eyes is needed. Cyanoacrylate adhesives have been studied extensively in Ophthalmology (3-6). Their success in the closure of corneal wounds suggested potential for the closure of scleral lacerations. If the application of tissue adhesives could be done in a rapid and effective manner, using only loupes for magnification, the management of these frequent combat wounds would be vastly improved.

MATERIALS AND METHODS

New Zealand White rabbits of either sex, weighing between 2.5 and 3.5 kg, were anesthetized using intramuscular injection of a ketamine and xylazine combination (25 mg/kg and 2.5 mg/kg). The right eye was dilated using 1% cyclopentolate and 10% phenylephrine. An eye examination to include slit lamp examination, IOP measurement, dilated fundus examination, and dark- and light-adapted bright-flash ERG was performed. The eye was prepped and draped in a sterile fashion. A peribulbar block using 2% xylocaine was given after which a 90 degree limbal peritomy was performed. A 6 mm scleral incision was created parallel and 3 mm posterior to the limbus with a #51 Beaver blade (R. Beaver Inc., Waltham, MA). Prolapsed vitreous was excised using cellulose sponges and scissors. The animals were randomized into three groups: the wound was either left open, closed using interrupted 7-0 Vicryl sutures, or closed using n-butyl cyanoacrylate adhesive (Histoacryl blau, B. Braun Melsungen AG, Melsungen, Germany). Cyanoacrylate was applied using a tuberculin syringe and a 26 gauge needle following careful apposition and drying of wound edges. The conjunctiva was closed with interrupted 6-0 plain gut sutures. Gentamicin, 20 mg (1/2 cc), was injected subconjunctivally, 180° from the wound, at the end of each case. Prior to enucleation, each rabbit was anesthetized with the ketamine and xylazine combination and the ocular examination repeated. The rabbit was then euthanized with intracardiac injection of 0.25 ml/kg of Euthanasia-6 (Veterinary Laboratory, Inc., Lenexa, KS). The eye

was enucleated, fixed in 10% formalin, grossed, paraffin embedded, serially sectioned, and stained with hematoxylin-eosin, Masson's trichrome, or alcian blue. Data were analyzed using Kruska-Wallis oneway nonparametric analysis of variance. For the wound integrity experiments, the rabbits were anesthetized as stated above including the peribulbar block. A 20 gauge cannula was inserted into the vitreous cavity and connected to both a pressure transducer and a liter bag of sterile saline. IOP was elevated by inflating a sphygmomanometer around the bag of saline or by digital massage of the globe. The IOP measured by the transducer was confirmed using a Schiotz tonometer. Wound integrity was monitored by Seidel testing (disappearance or dilution of fluorescein overlying the wound). This protocol was executed in accordance with the animal use guidelines set forth by The Association for Research in Vision and Ophthalmology.

RESULTS

Figures 1 - 3 demonstrate the technique used to close the full thickness scleral lacerations with cyanoacrylate adhesive. The equipment needed was minimal and consisted of commonly used ophthalmic instruments (Fig. 4). Histopathologic examination revealed the formation of a fibrous bridge between the wound edges in all animals by two weeks, regardless of treatment. Figure 5 is an example of an open eye (neither glued nor sutured) prior to a collagenous fibrous bridge formation. Note the absence of collagen within the wound (collagen stains blue, as in sclera). Figure 6 is an example of a wound in an eye seven days after closure with cyanoacrylate adhesive. Note blue staining collagen within the wound.

Prior to fibrous bridge formation, intraocular pressures and dark-adapted ERG a- and b-wave amplitudes were lower in open eyes compared to those in which wounds were closed surgically using cyanoacrylate or suture (Table). Note the profound hypotony in the OPEN eyes. Anterior chamber flare was comparatively increased in

the OPEN group. There was not a statistically significant difference in the amount of anterior chamber cellular reaction among the groups (Table).

Figures 7 and 8 are representative intraocular pressure tracings. Figure 7 demonstrates a gradual increase in IOP from a baseline of 19 mm Hg to a maximum of 200 mm Hg over 5 minutes. Not shown is the maintenance of IOP at 200 mm Hg for up to 5 minutes without evidence of wound leak as determined by a drop in IOP and/or positive Seidel test. Figure 8 is a continuation of the same tracing during which IOP was rapidly increased and decreased by digital massage (following sustained IOP increase). During the phase of rapidly changing IOP there was no evidence of wound leak.

DISCUSSION

Histopathologic analysis of the wounds revealed that all animals formed a fibrous bridge closing the scleral lacerations by two weeks. Prior to this, eyes closed with either sutures or cyanoacrylate adhesive maintained more normal intraocular pressure and ERG values. Significantly more anterior chamber flare was noted in the open eyes, most likely reflecting their profound hypotony. There was no statistically significant difference in the amount of intraocular inflammation as measured by anterior chamber cellular reaction among the three groups. The clinical course of glued eyes compared favorably with the sutured group. No significant differences in any of the measured parameters were noted among the three groups following formation of the fibrous bridge. Eyes that were closed with cyanoacrylate adhesive were shown to withstand both sustained elevation of intraocular pressure and vigorous ocular massage without wound leakage as determined by Seidel testing.

CONCLUSIONS

A large number of ocular injuries will occur in any future armed conflict. Ophthalmologists near the battlefield will have limited time and resources to manage lacerated eyes. Definitive management of severely injured eyes will occur in medical centers remote from the battlefield. This study demonstrates the efficacy of cyanoacrylate adhesive in the temporary closure of scleral lacerations. The application of cyanoacrylate adhesive requires minimal time and equipment. Eyes closed with cyanoacrylate adhesive will withstand the increases in intraocular pressure expected to occur during air evacuation or inadvertent mechanical manipulation of the globe.

REFERENCES

1. Cotter F and Lapiana FG. Eye Casualty Reduction by Eye Armor. Military Medicine. 1991; 156(3):126.
2. Levin M and D'Amico D. in Eye Trauma, Eds. Shingleton et al, 1991, Mosby-Year Book, Inc., St. Louis, MO.
3. Bloomfield S, Barnert AH, and Kanter P. The Use of Eastman 910 Monomer as an Adhesive in Ocular Surgery. I. Biologic Effects on Ocular Tissues. II. Effectiveness in Closure of Limbal Wounds in Rabbits. American Journal of Ophthalmology. 1963; 55:742.
4. Munton CG. Tissue Adhesive in Ocular Surgery: a Prospective Study. Exp Eye Res. 1971; 11(1):1.
5. Refojo MF, Dolman CH, and Koliopoulous J. Adhesives in Ophthalmology: a Review. Survey of Ophthalmology. 1971; 15:217.
6. Hirst LW, Smiddy WE, and De Juan E. Tissue Adhesive Therapy for Corneal Perforations. Aust J Ophthalmol. 1983; 11(2):113.

THIS RESEARCH WAS SUPPORTED BY THE UNITED STATES ARMY MEDICAL RESEARCH AND DEVELOPMENT COMMAND, MIPR #90MM0587

FIGURE 1: Full-thickness scleral laceration prior to closure.

FIGURE 2: Wound is closed with forceps following excision of prolapsed vitreous. The edges must be carefully apposed and dried prior to application of cyanoacrylate adhesive.

FIGURE 3: Securely closed wound after application of cyanoacrylate.

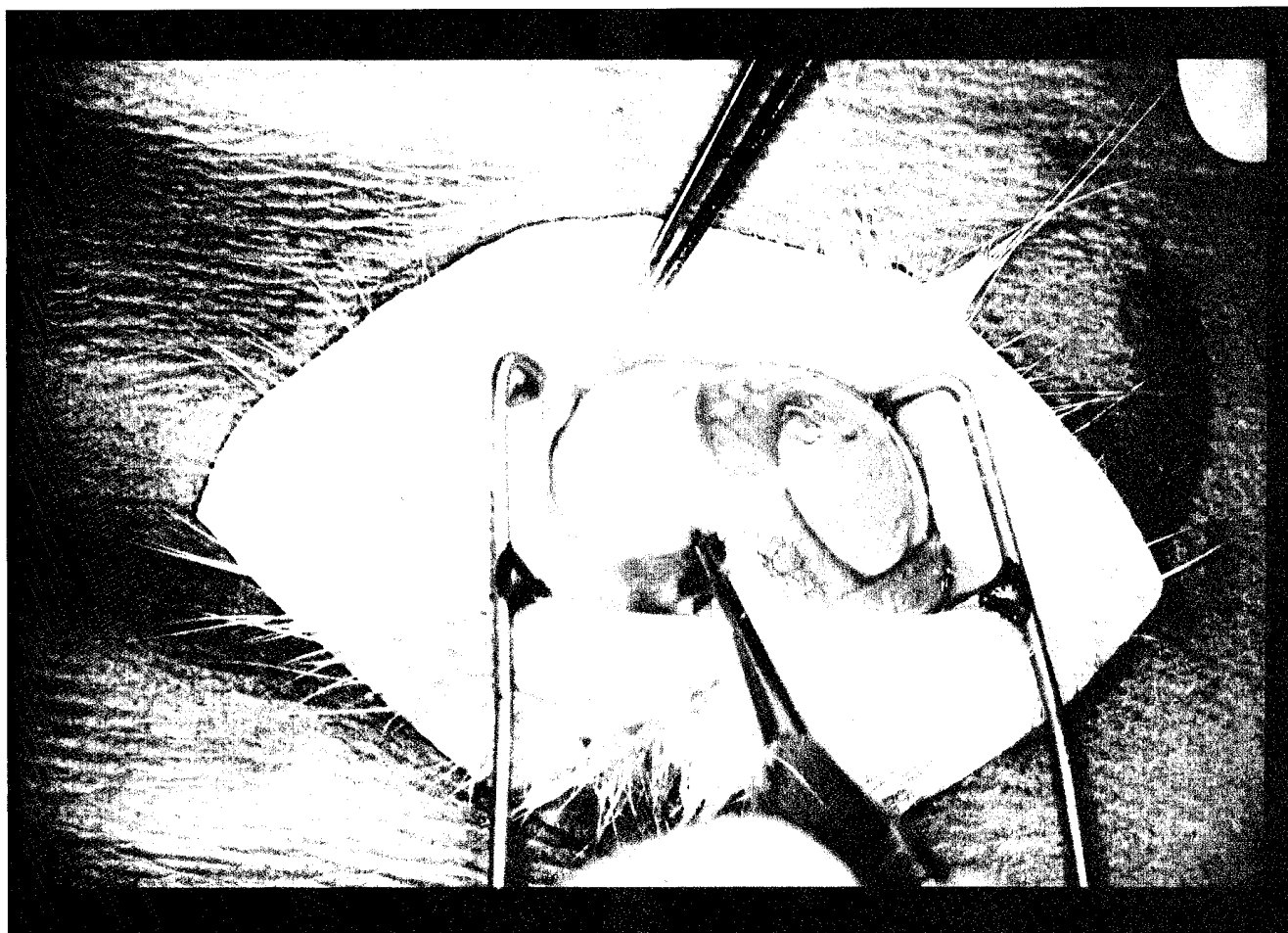

FIGURE 4: Equipment used to close scleral lacerations with cyanoacrylate adhesive.

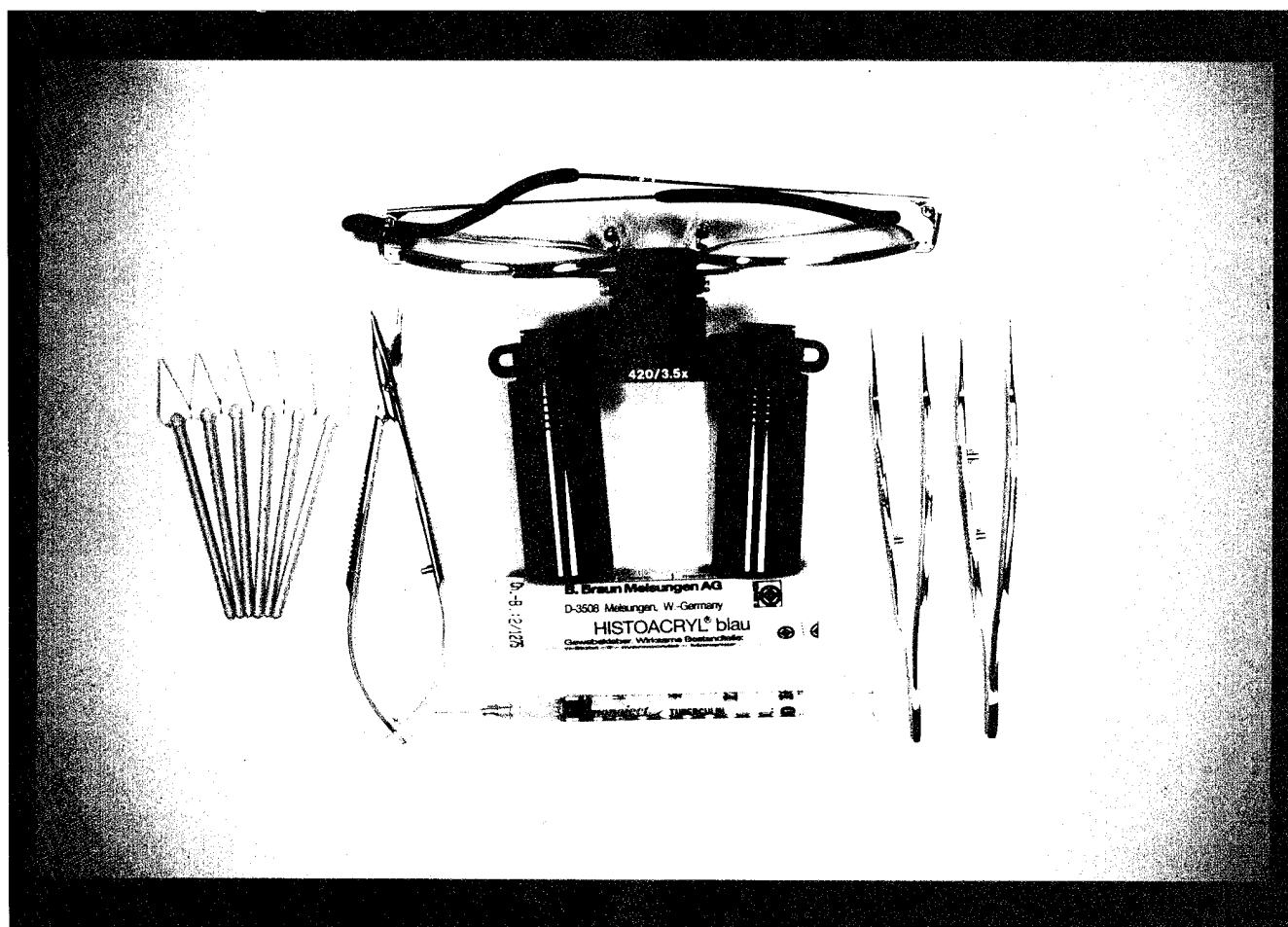

FIGURE 5: Histopathological section of OPEN eye (neither glued nor sutured) prior to fibrous bridge formations (Masson's trichrome stain; original magnification 10 x).

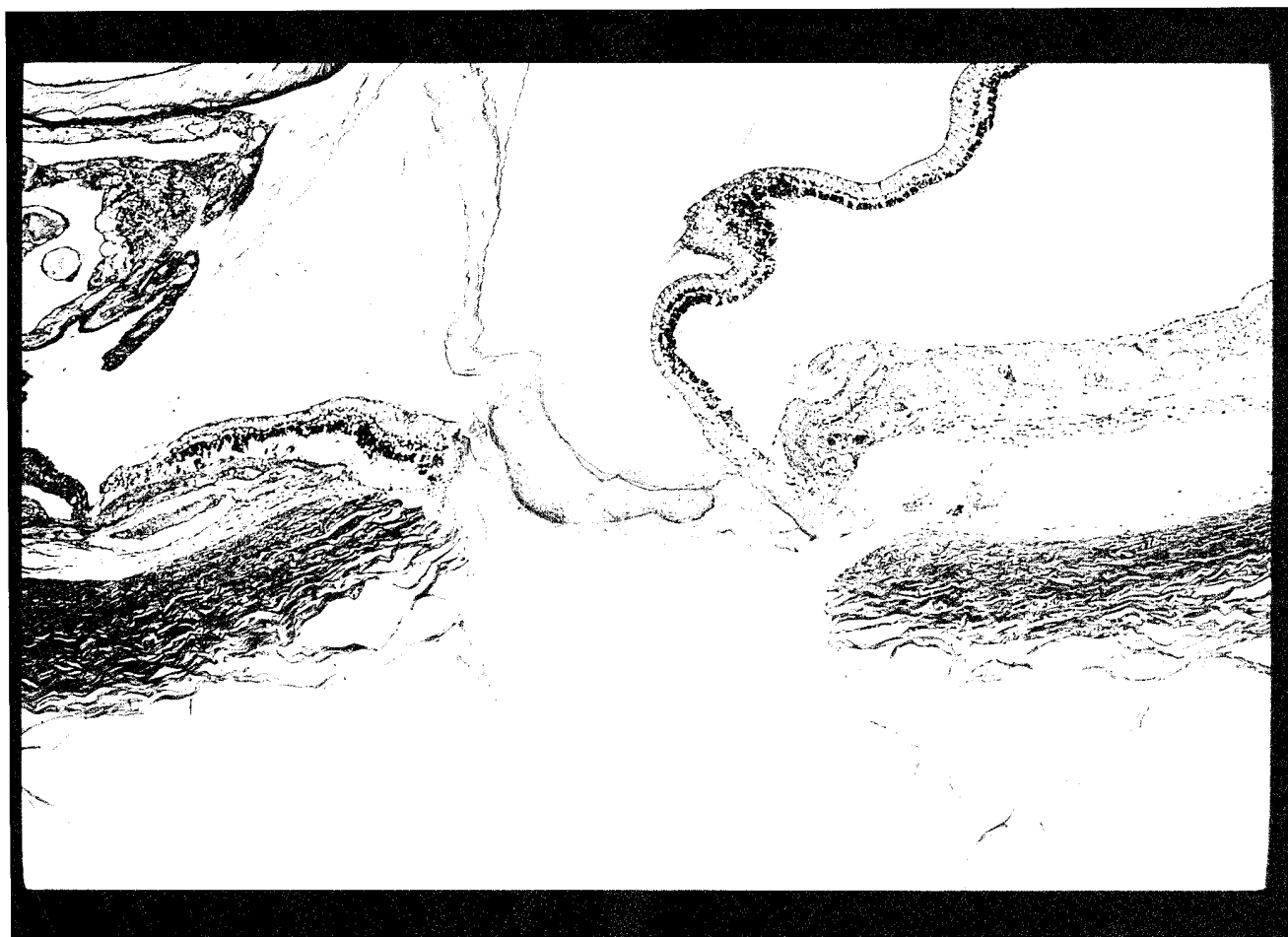

FIGURE 6: Histopathologic section of an eye seven days after closure using cyanoacrylate adhesive (Masson's trichrome stain; original magnification 10 x).



	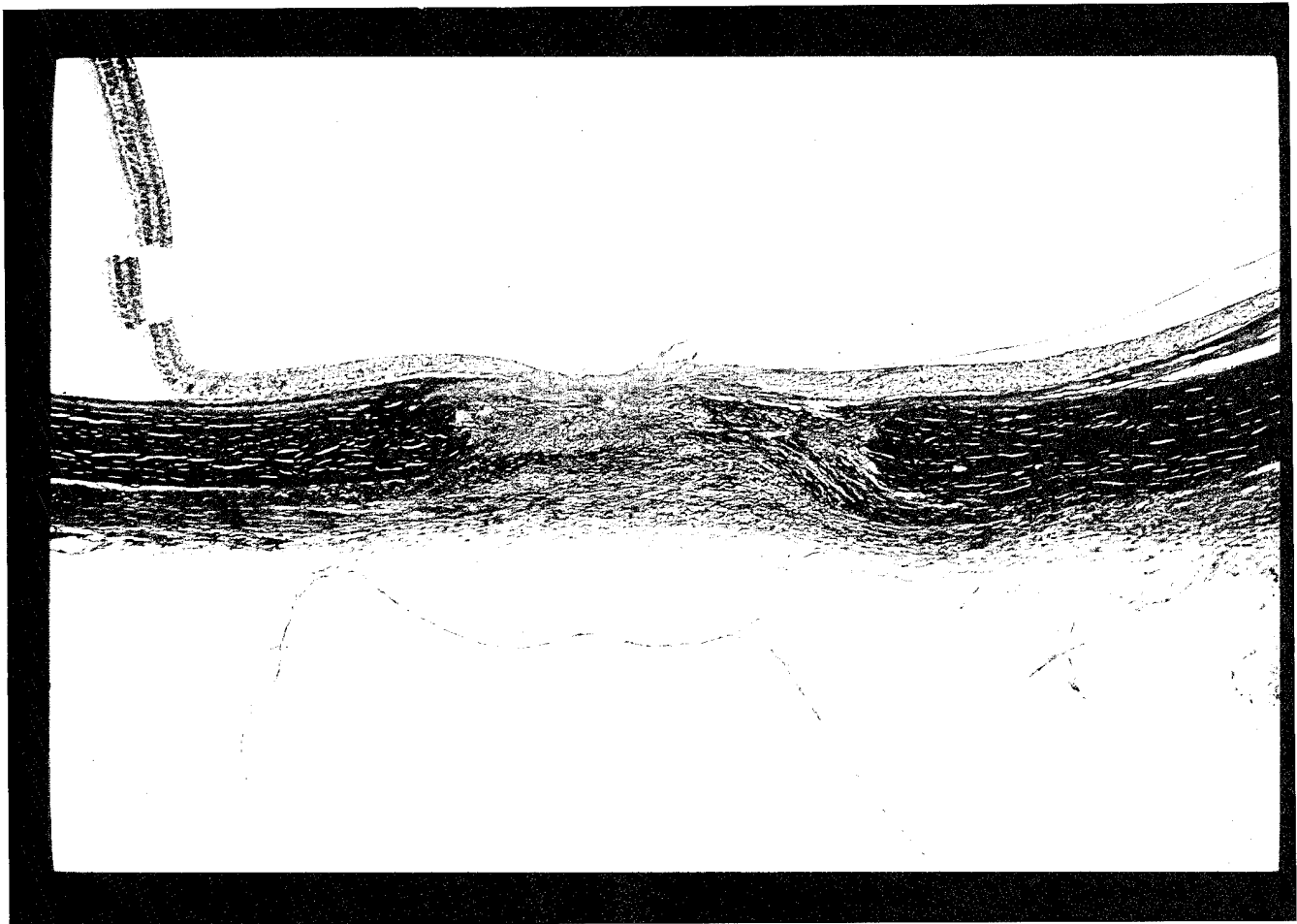 OPEN (n=5)	CA (n=15)	SUTURE (n=6)	
IOP (mm Hg)	0.0± 0.0	9.0± 2.1	13.0± 3.2	P=0.0246
a-wave (mV)	40.7±11.9	68.8± 6.8	89.9± 8.0	P=0.0304
b-wave (mV)	83.0±22.6	176.2±16.3	193.4±13.0	P=0.0111
Flare (0-4+)	2.8± 0.2	0.9± 0.3	0.3± 0.2	P=0.0029
Cell (0-4+)	2.2± 0.9	0.5± 0.3	0.8± 0.5	P=0.1396

Mean ± SEM

FIGURE 7: Intraocular pressure tracing ranging from a baseline of 19 mm Hg to a maximum of 200 mm Hg. Stepwise increases represent successive pumps of the sphygmomanometer around the bag of saline.

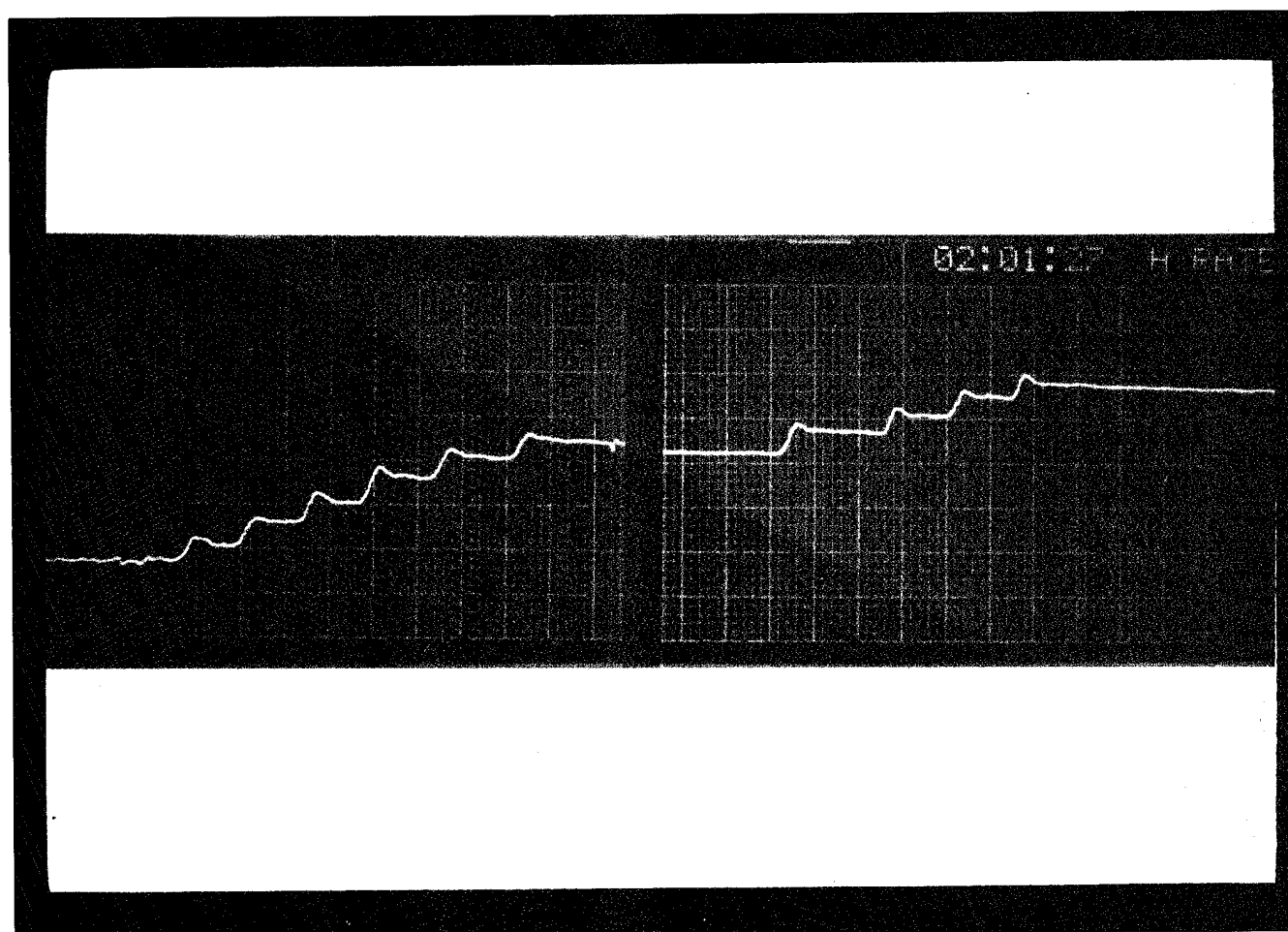

FIGURE 8: Continuation of tracing in Fig. 8. The large and rapid fluctuations in IOP are the result of digital message of the globe.



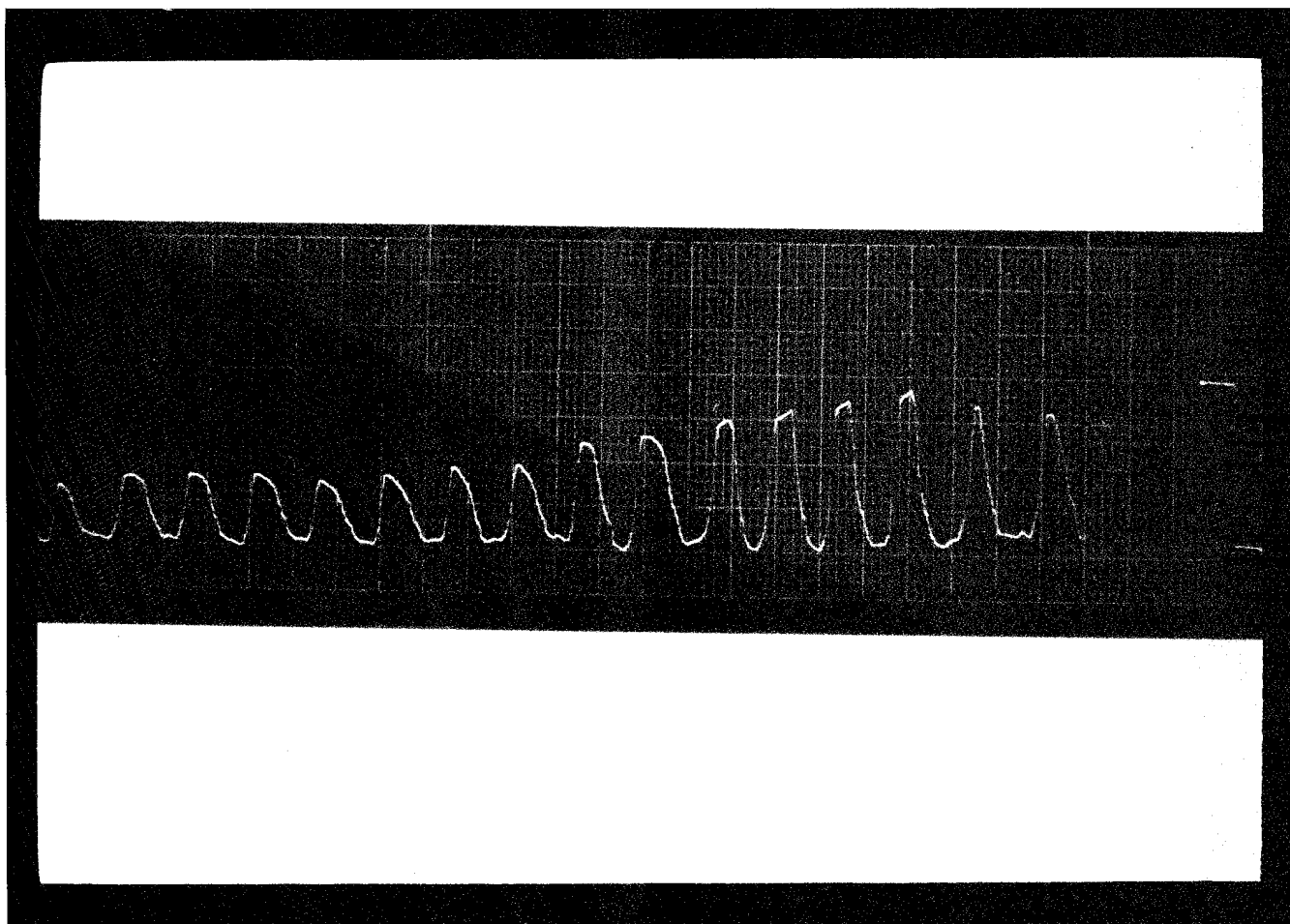

Publications:

Cavallaro, B., Ward, T., Peele, K., Hollifield, R., Wertz, F.,
Closure of Scleral Lacerations with Cyanoacrylate Adhesive. Investigative Ophthalmology and
Visual Science. 1992; 33(4):abstract 3095.

CLOSURE OF SCLERAL LACERATIONS WITH CYANOACRYLATE ADHESIVE. Brian F. Cavallaro, Thomas P. Ward, Kimberly A. Peele, Rodney D. Hollifield, and F. Denton Wertz, III. Walter Reed Army Medical Center, Washington, DC
Ocular injuries are expected to comprise up to 10% of total casualties on the modern battlefield and would overwhelm the limited medical facilities available near front lines. An expedient method of stabilizing open eyes is needed. Our study was designed to evaluate the efficacy of cyanoacrylate adhesive (CA) in the temporary closure of scleral lacerations. A 6 mm laceration was created 3 mm posterior to the limbus in albino rabbits. The animals were randomized into three groups: standard closure with sutures (13), closure with CA (18), or untreated (16). The animals were evaluated by clinical exam, intraocular pressure (IOP), and bright-flash electroretinogram (ERG) prior to both wound placement and enucleation. The animals were euthanized at 2 days, 1, 2, 4, and 8 weeks. On histopathologic examination, a fibrous bridge was noted in all animals by 2 weeks. Prior to fibrous bridge formation, IOP's and dark-adapted ERG a- and b-wave amplitudes were significantly lower in open eyes compared to those in which wounds were surgically closed using CA or suture.

	OPEN	CA	SUTURED	
IOP (mmHg)	0.0 ± 0.0	7.8 ± 2.5	13.0 ± 3.0	*P=0.0440
a-wave (mV)	30.9 ± 9.9	72.5 ± 9.0	89.6 ± 8.7	*P=0.0146
b-wave (mV)	69.3 ± 26.7	179.6 ± 21.2	193.4 ± 14.2	*P=0.0182

*Using Kruskal-Wallis One-way ANOVA; mean ± SEM

A trend toward delayed wound closure was noted on histopathologic analysis of the glued eyes examined within the first 2 weeks. Otherwise, the clinical course of the CA group compared favorably with eyes closed by the standard suture technique. This study supports the efficacy of using cyanoacrylate adhesive as a temporary, battlefield expedient method of closing scleral lacerations.